Cavities of the heart

Cavities of the heart



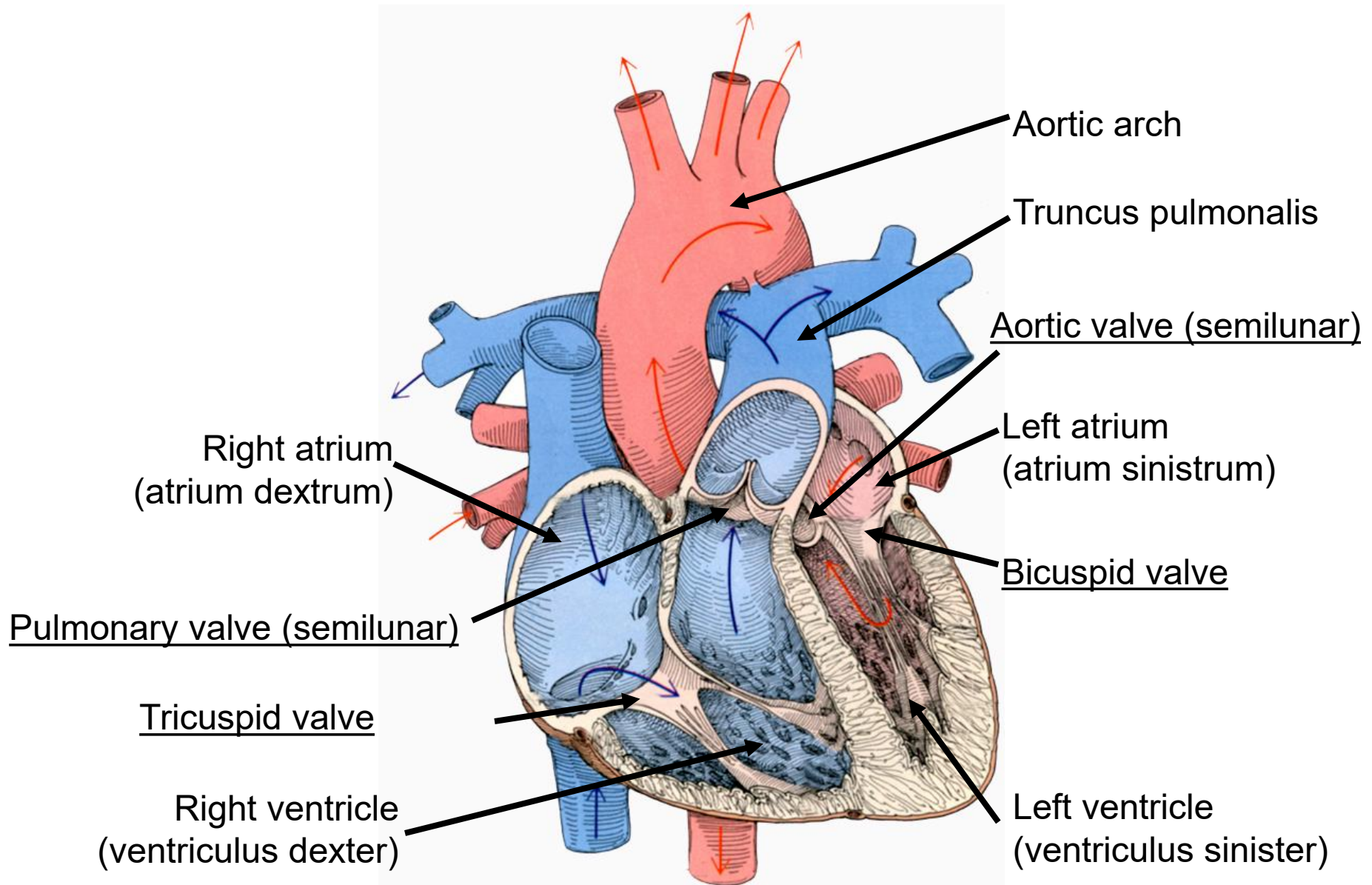

RIGHT ATRIUM

anterior view

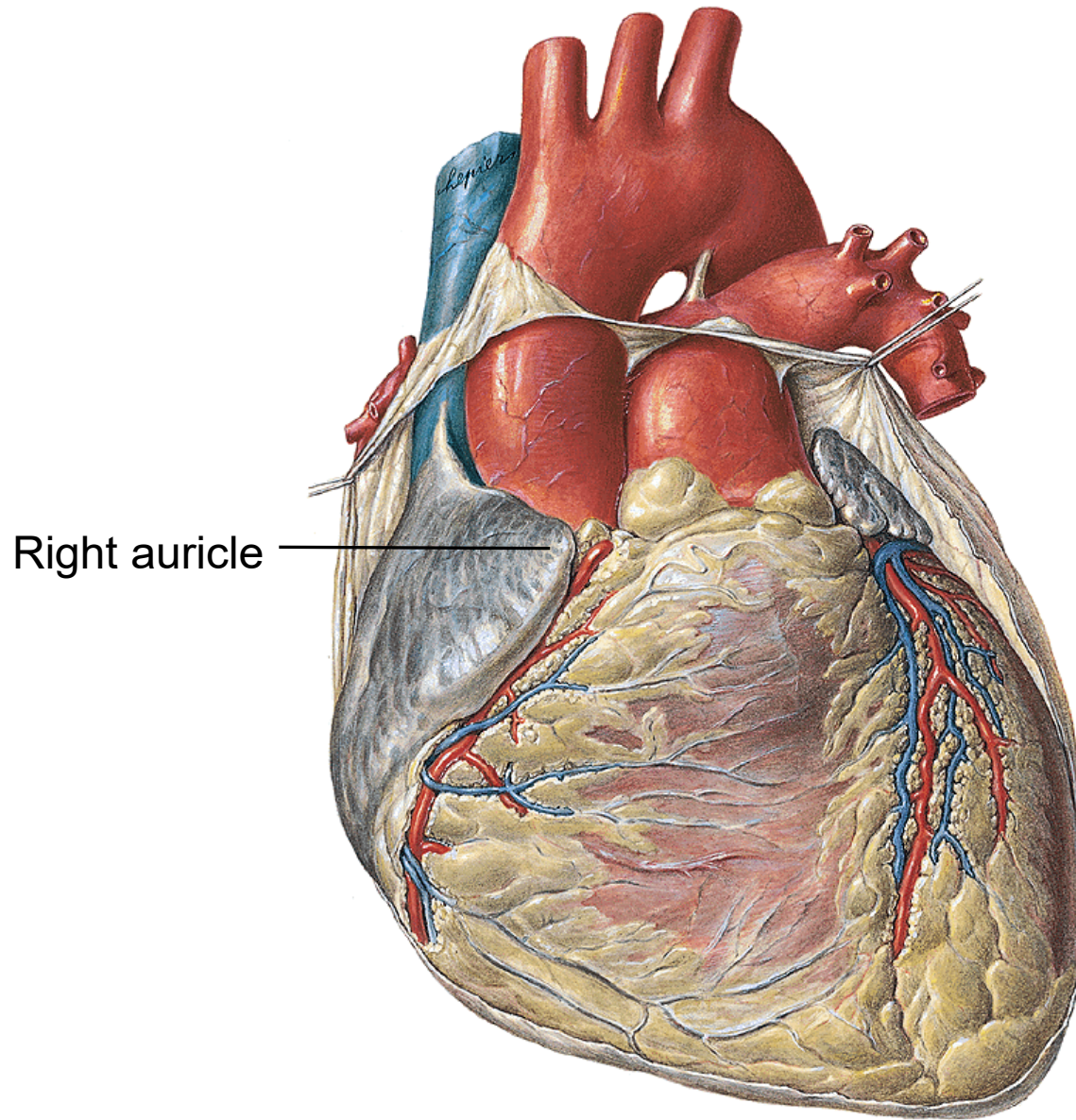

Right

Left

RIGHT ATRIUM

view from right



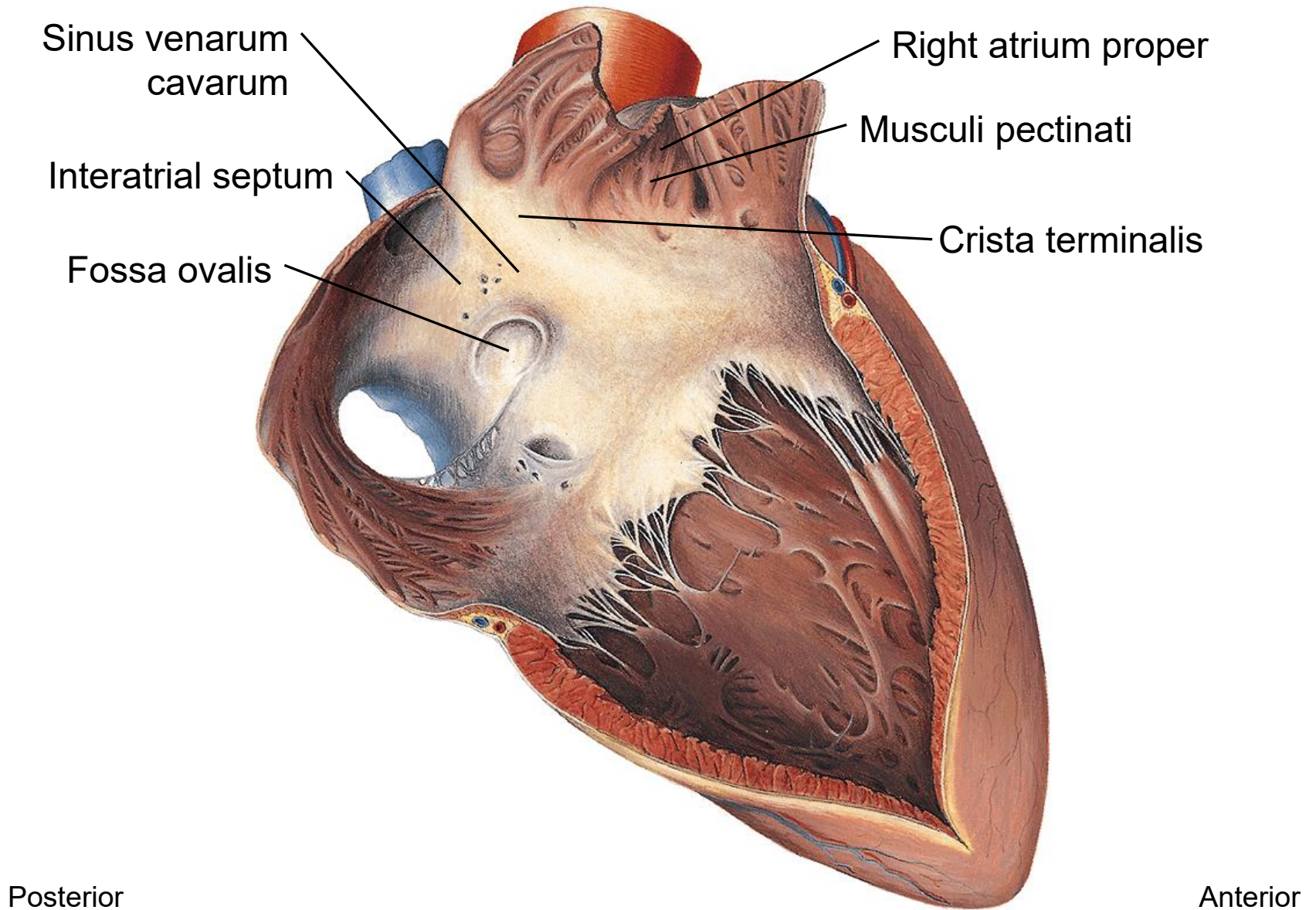

RIGHT ATRIUM view from right





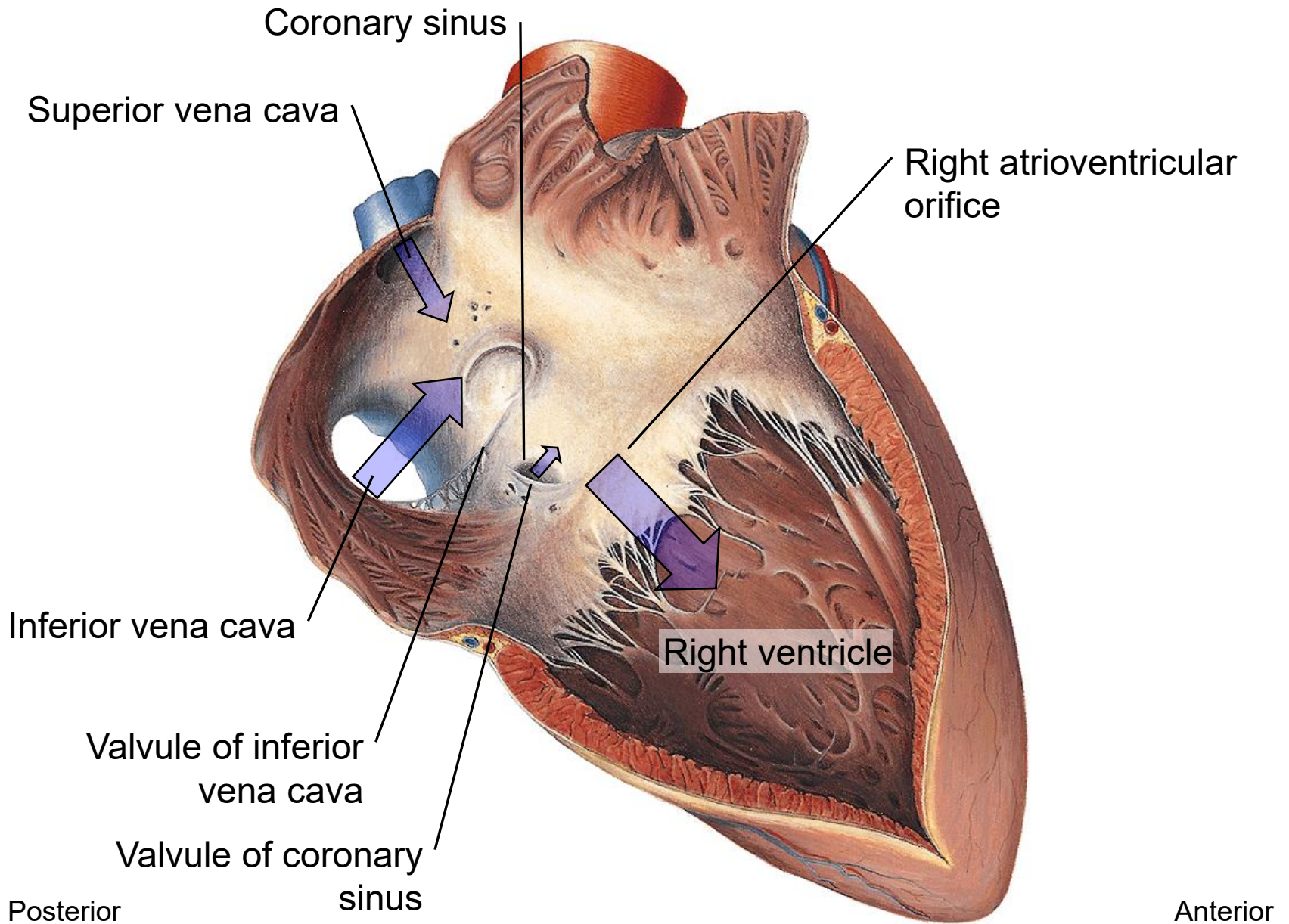

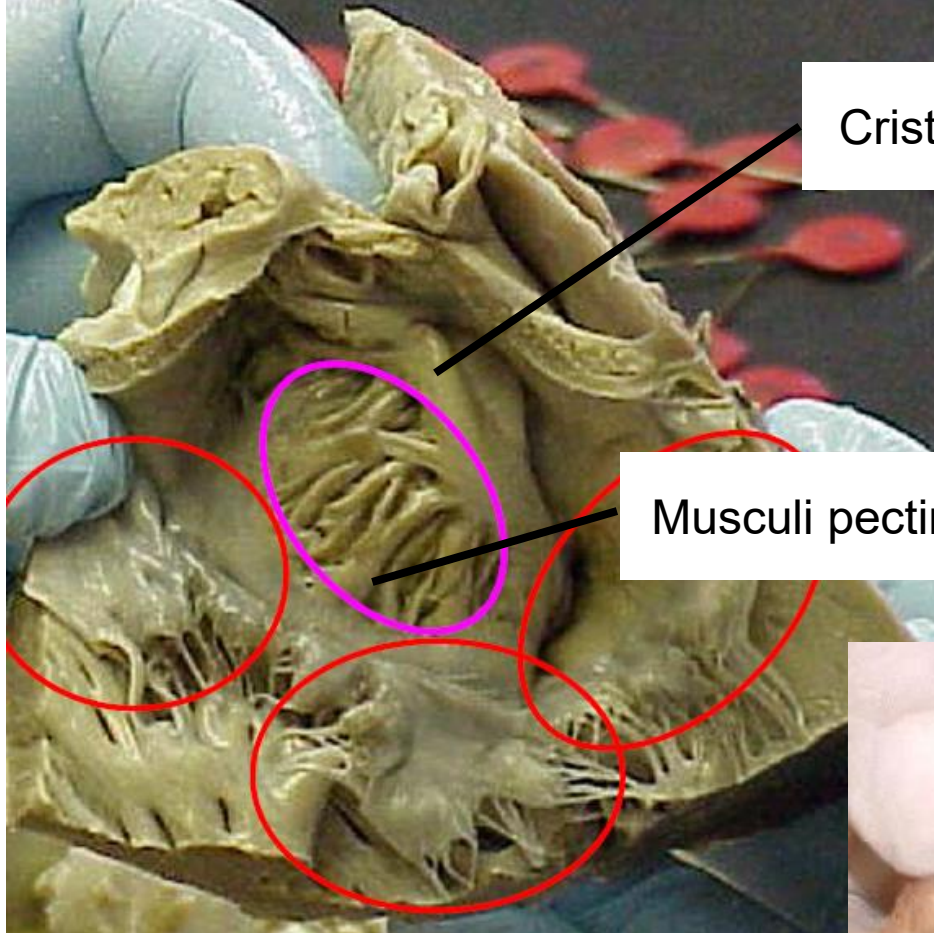

Crista terminalis

Musculi pectinati



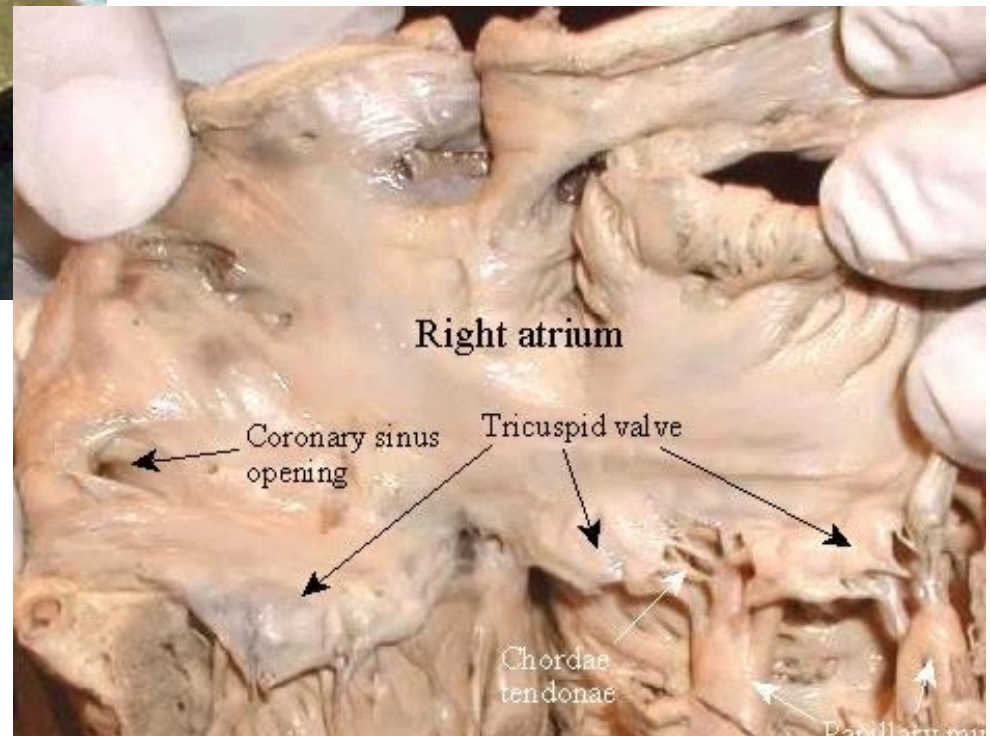

Right atrium

Coronary sinus
opening

Tricuspid valve

Chordae
tendonae

Papillary m.

RIGHT VENTRICLE

anterior view



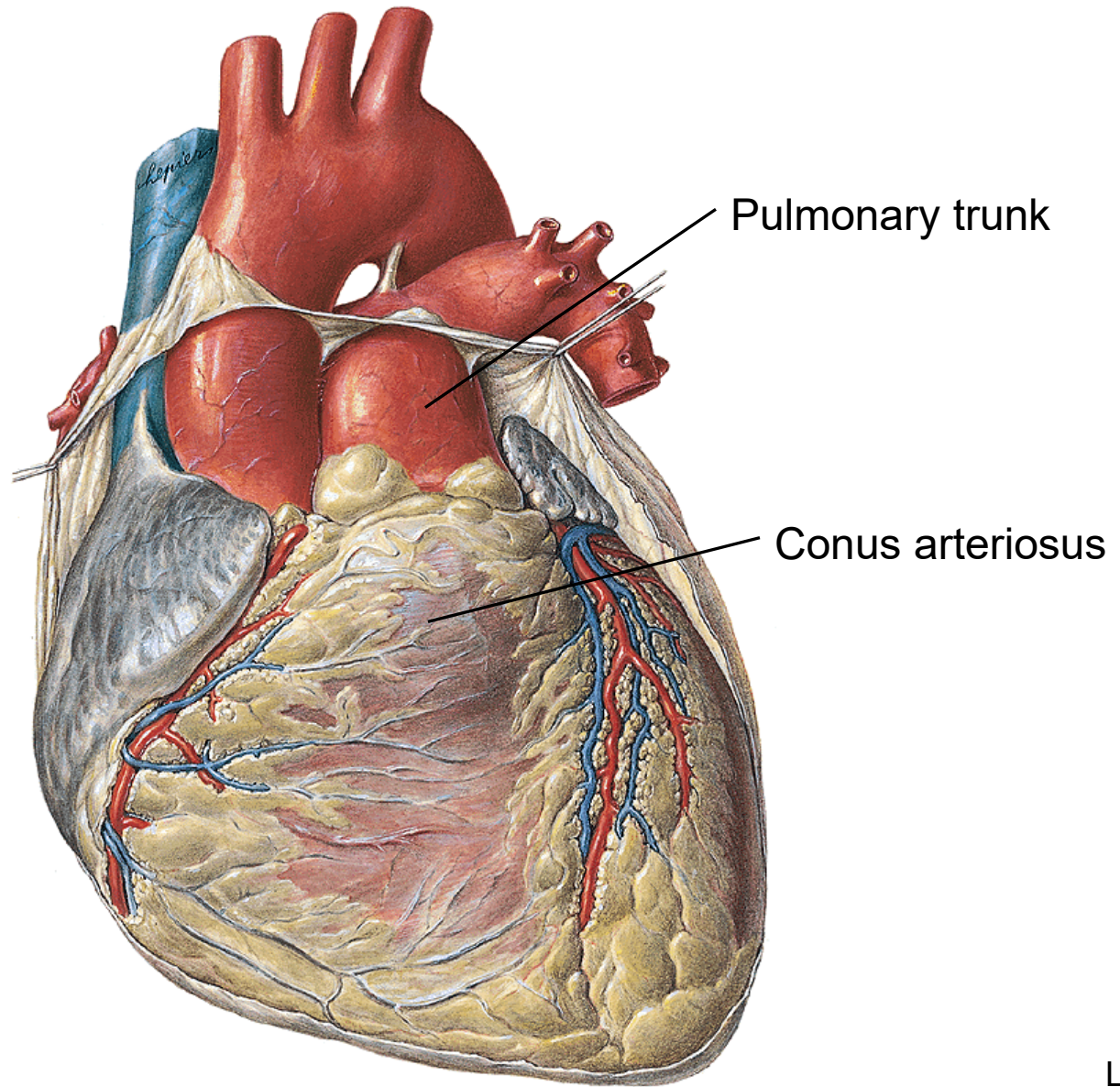

RIGHT VENTRICLE view from right



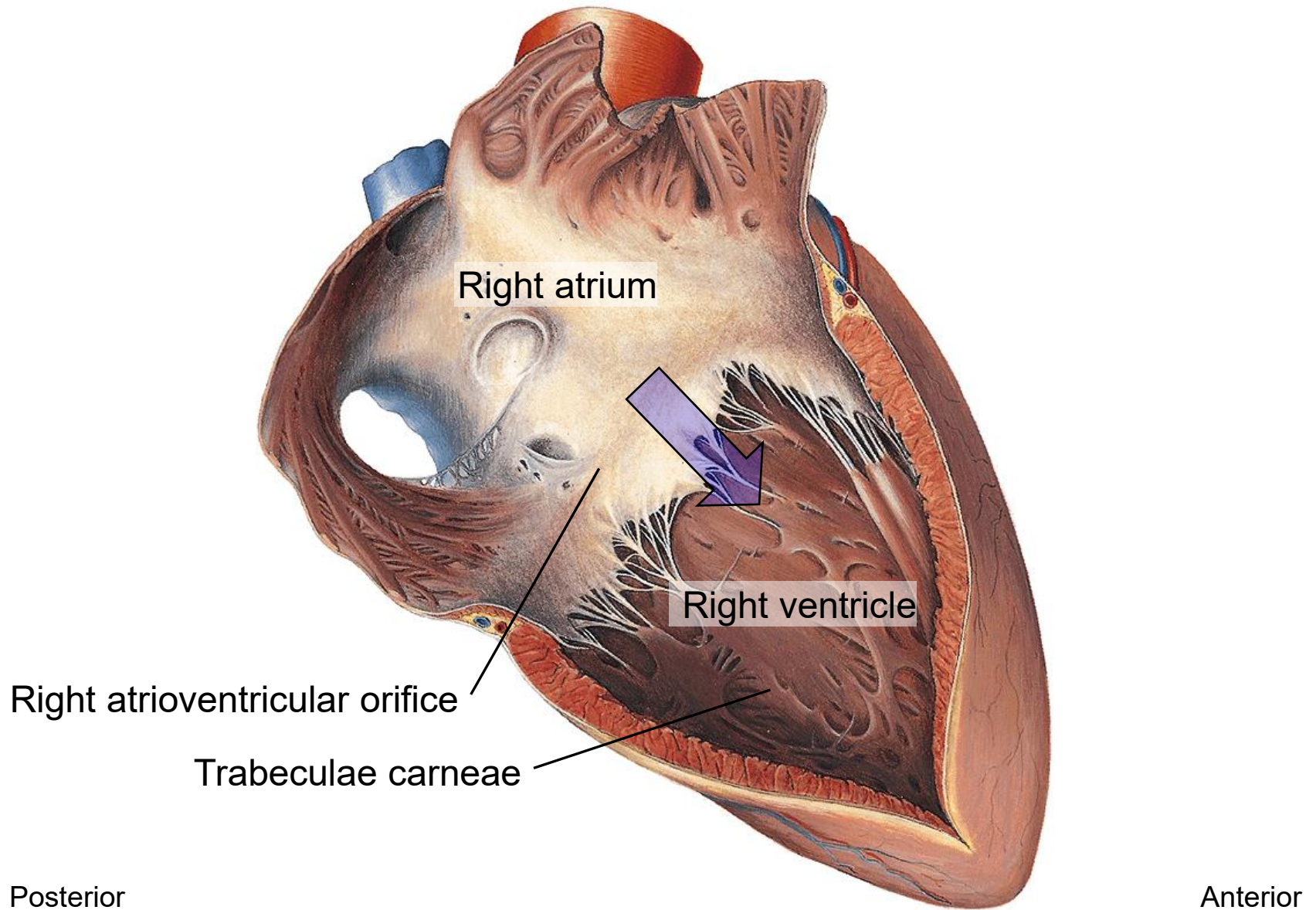

RIGHT VENTRICLE view from right



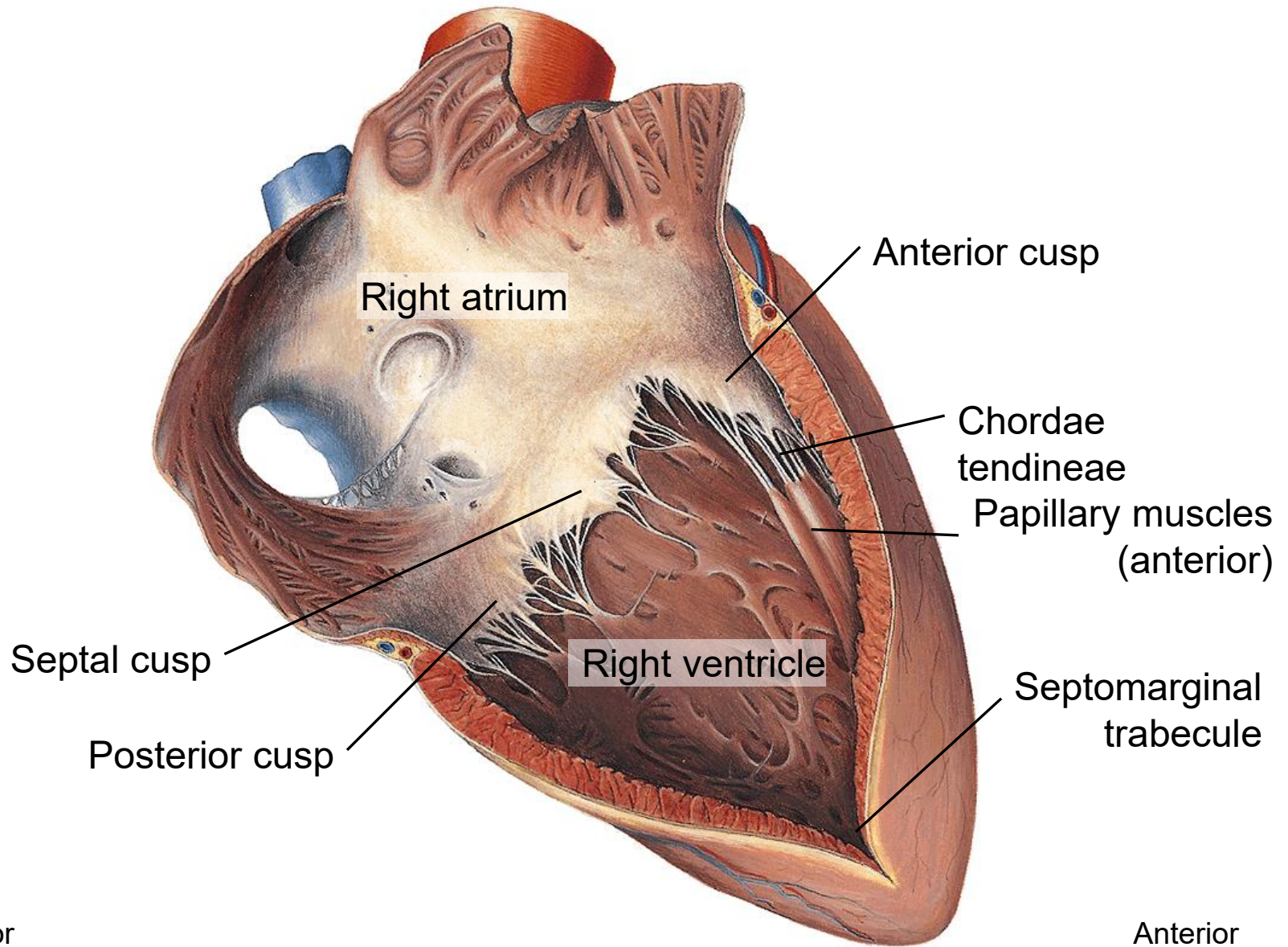

DIRECTION OF BLOOD FLOW



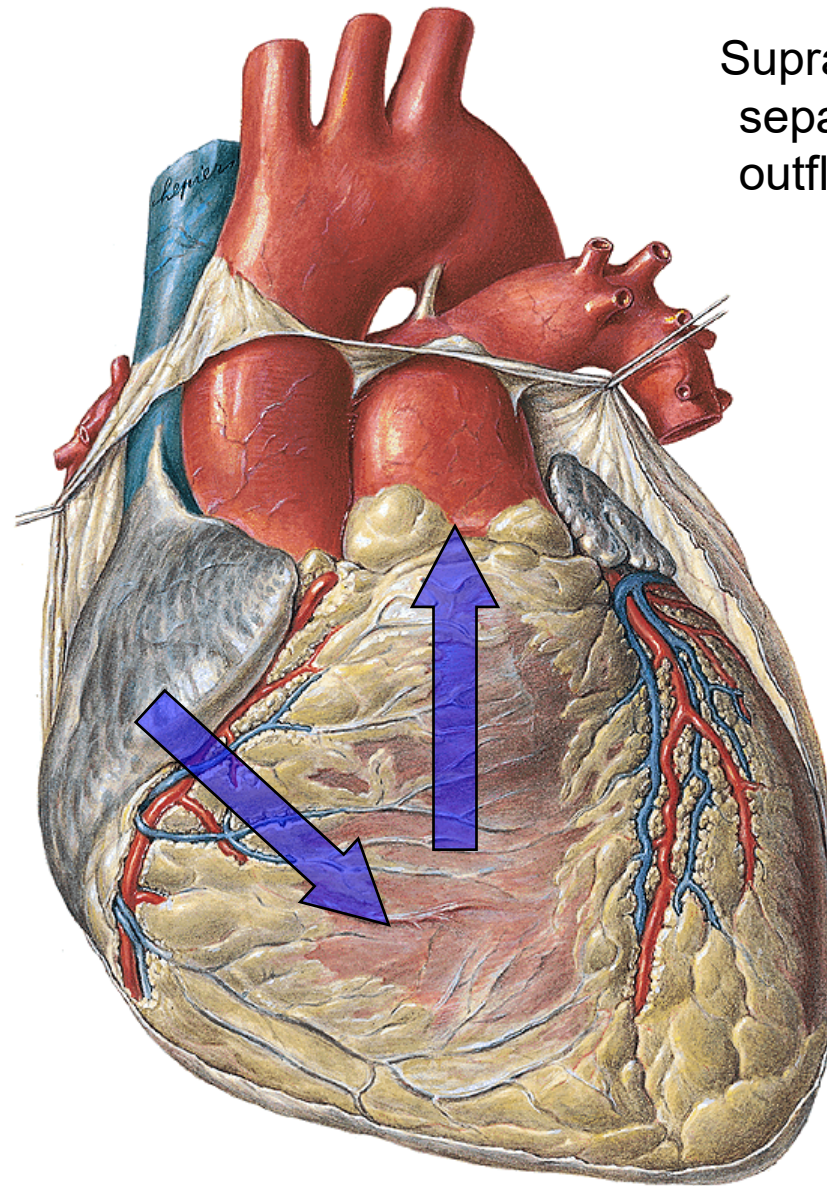

Supraventricular crest:
separates inflow and
outflow tracts

Right

Left



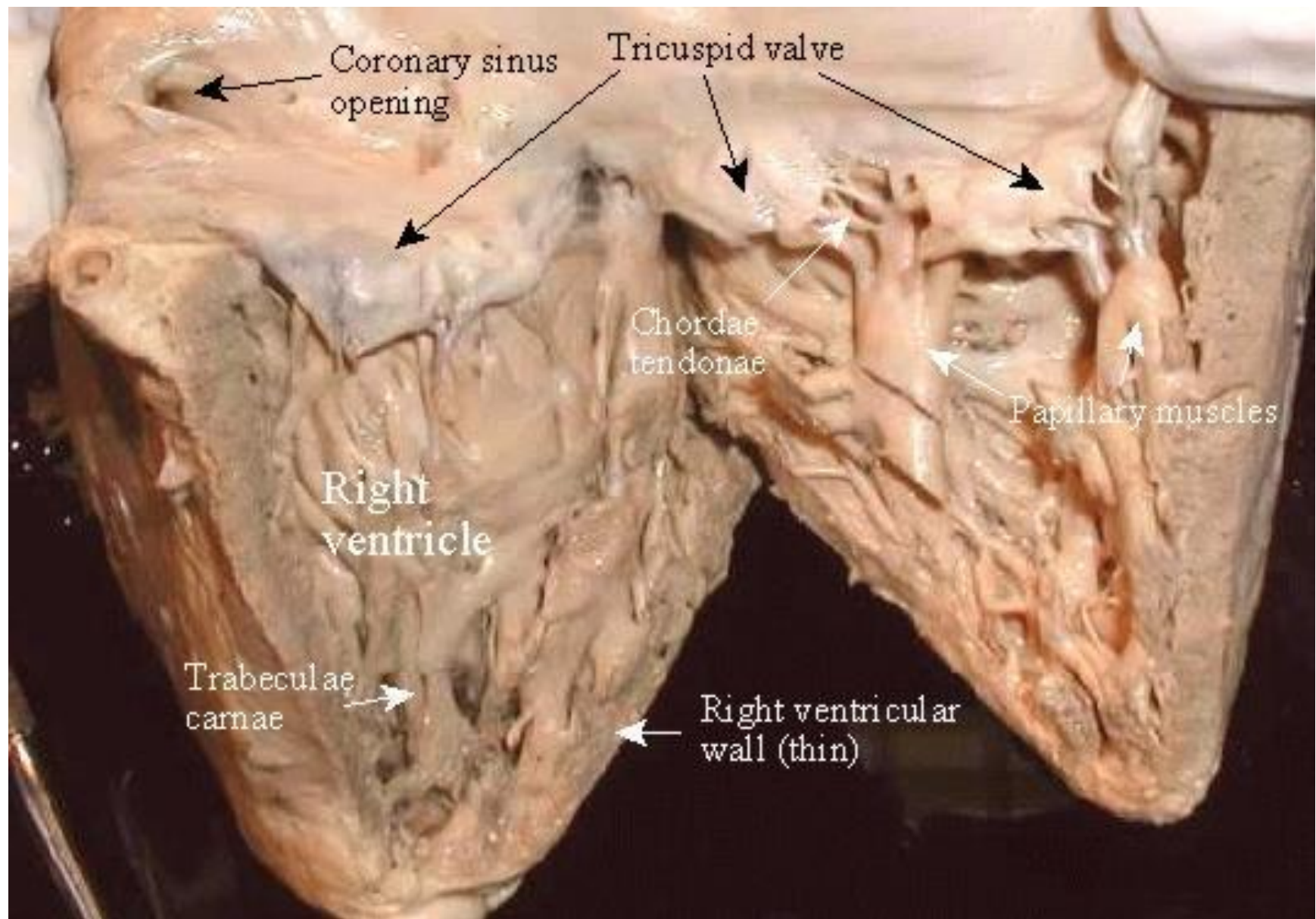

LEFT ATRIUM posterior view

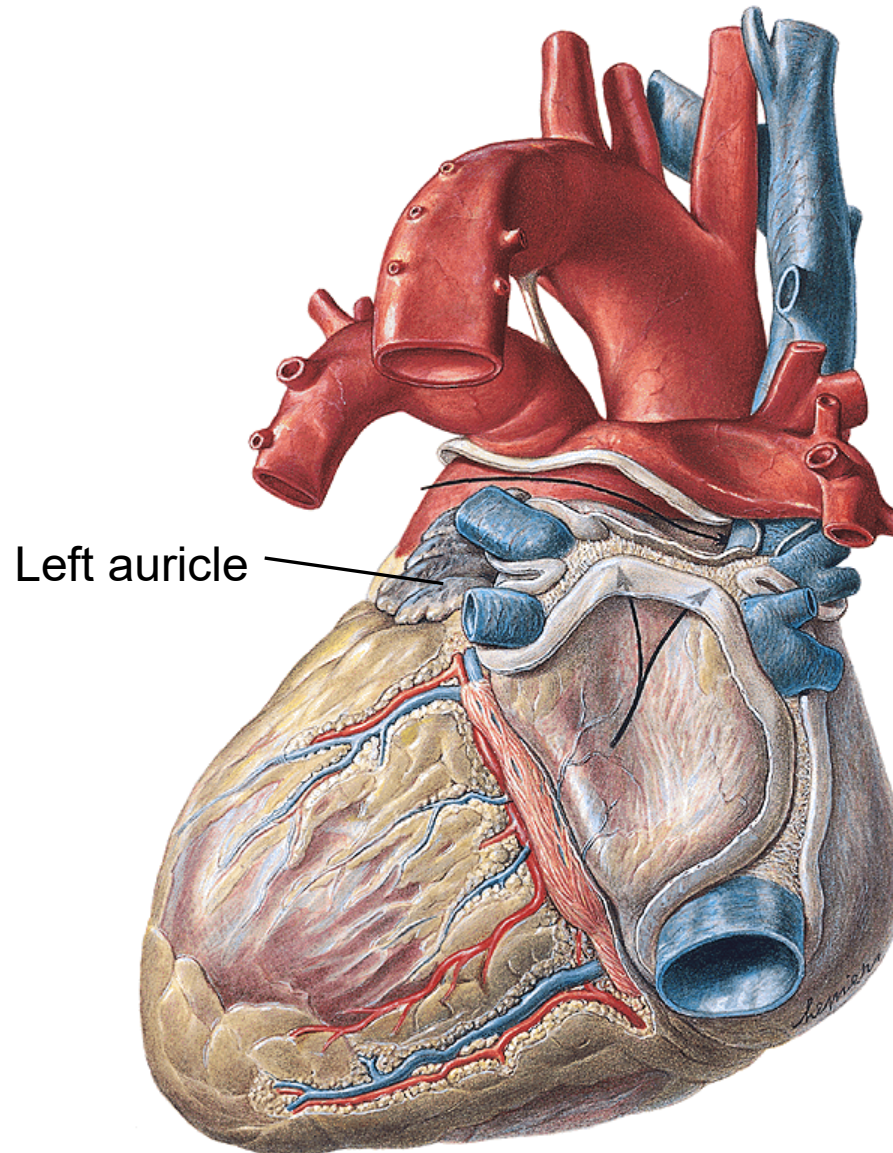

Left

Right

LEFT ATRIUM

view from left

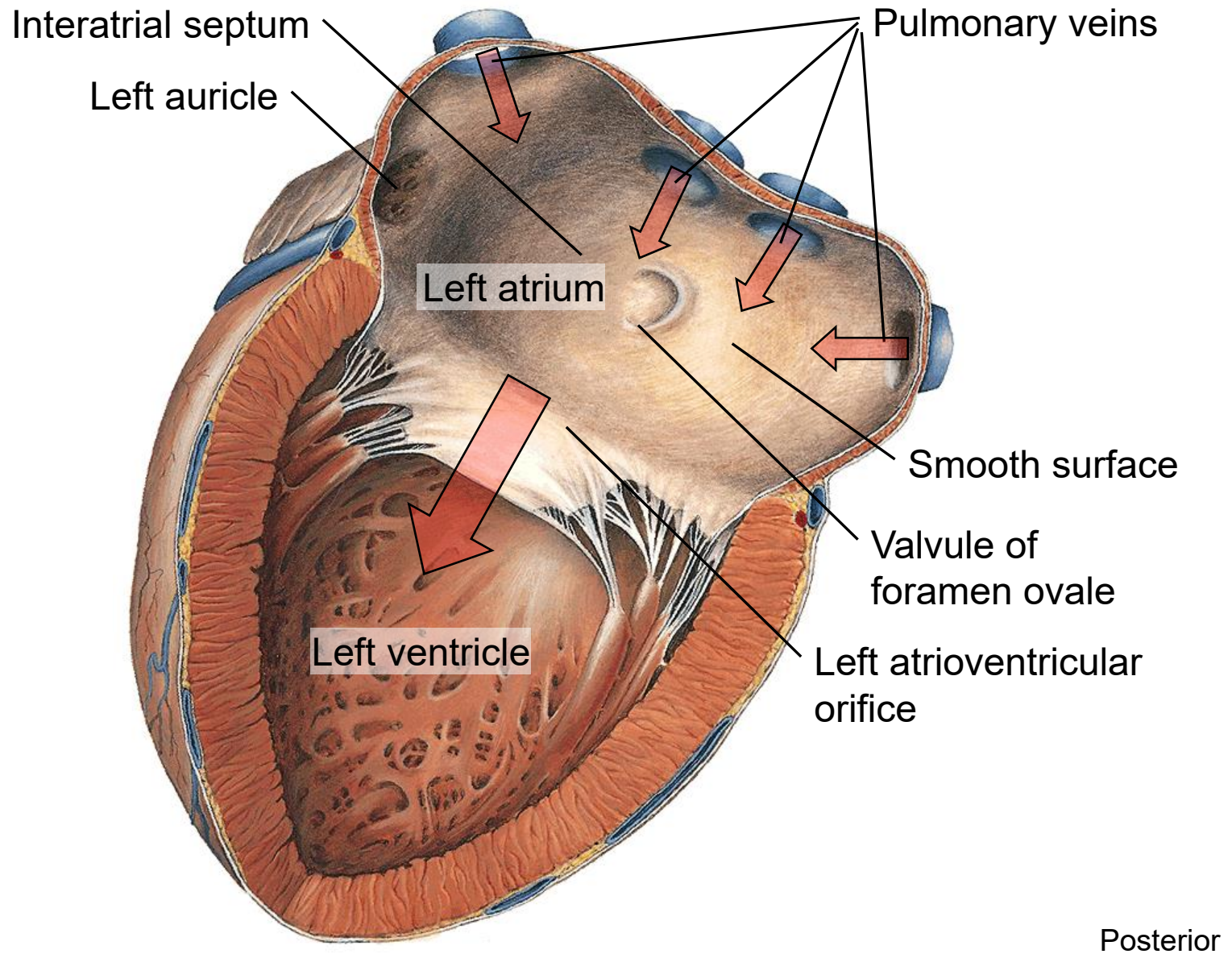

LEFT ATRIUM view from left



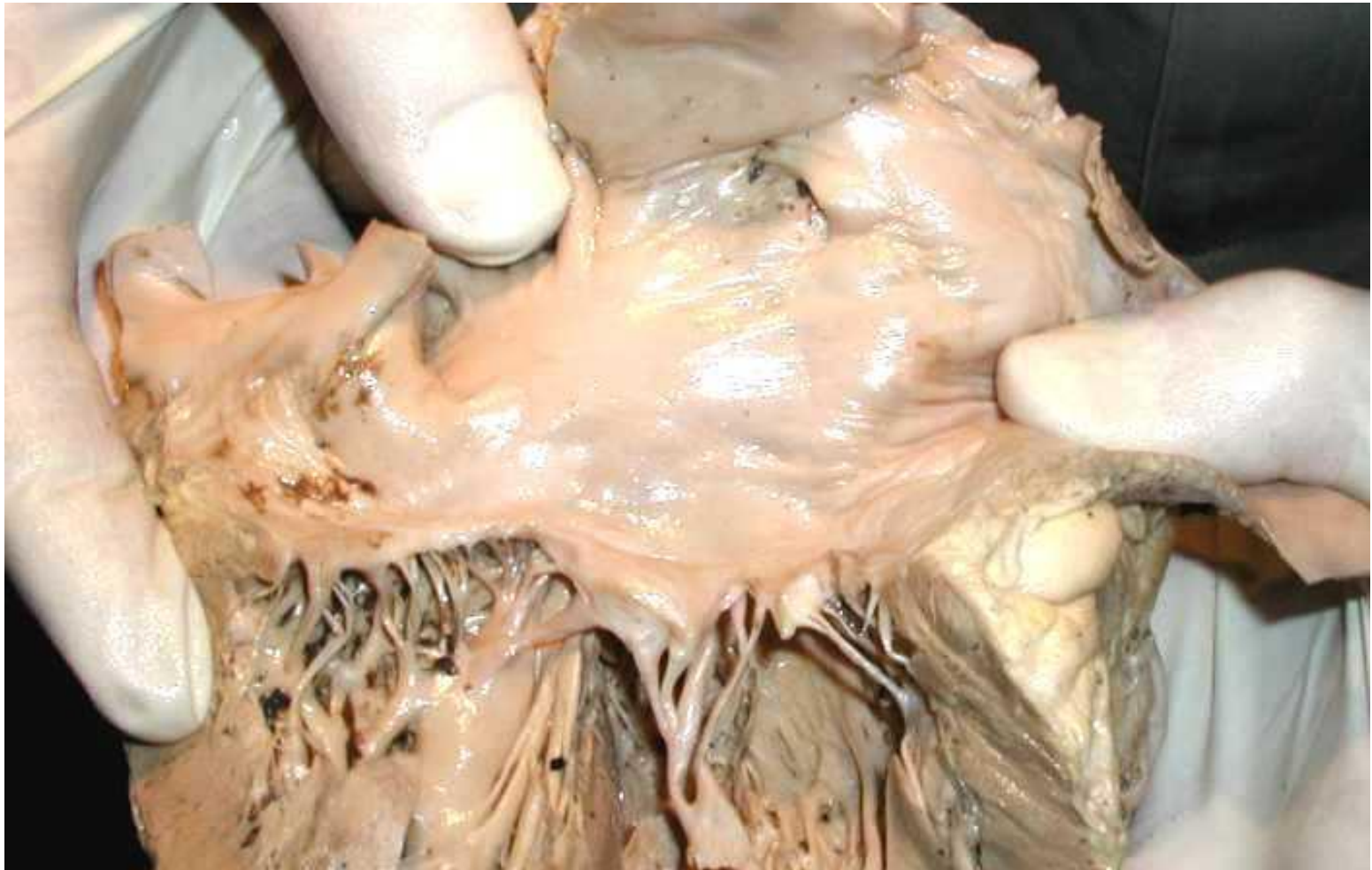

LEFT VENTRICLE

posterior view

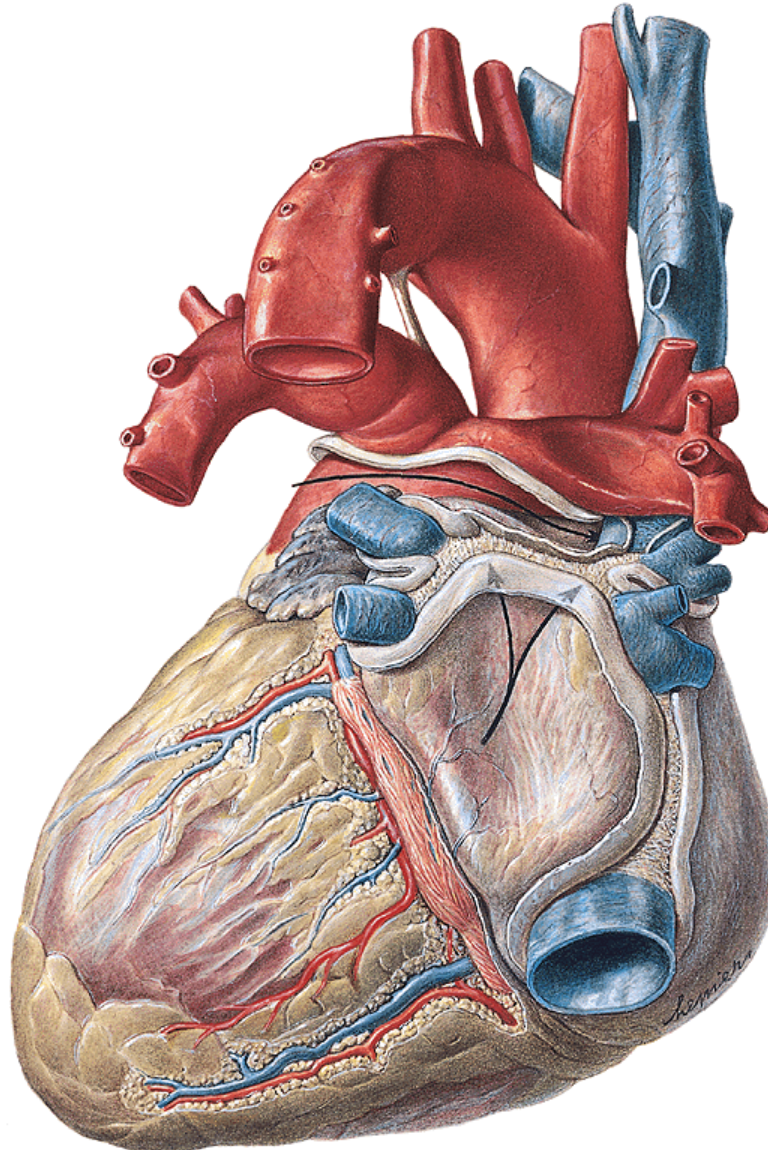

Left

Right

LEFT VENTRICLE

view from left

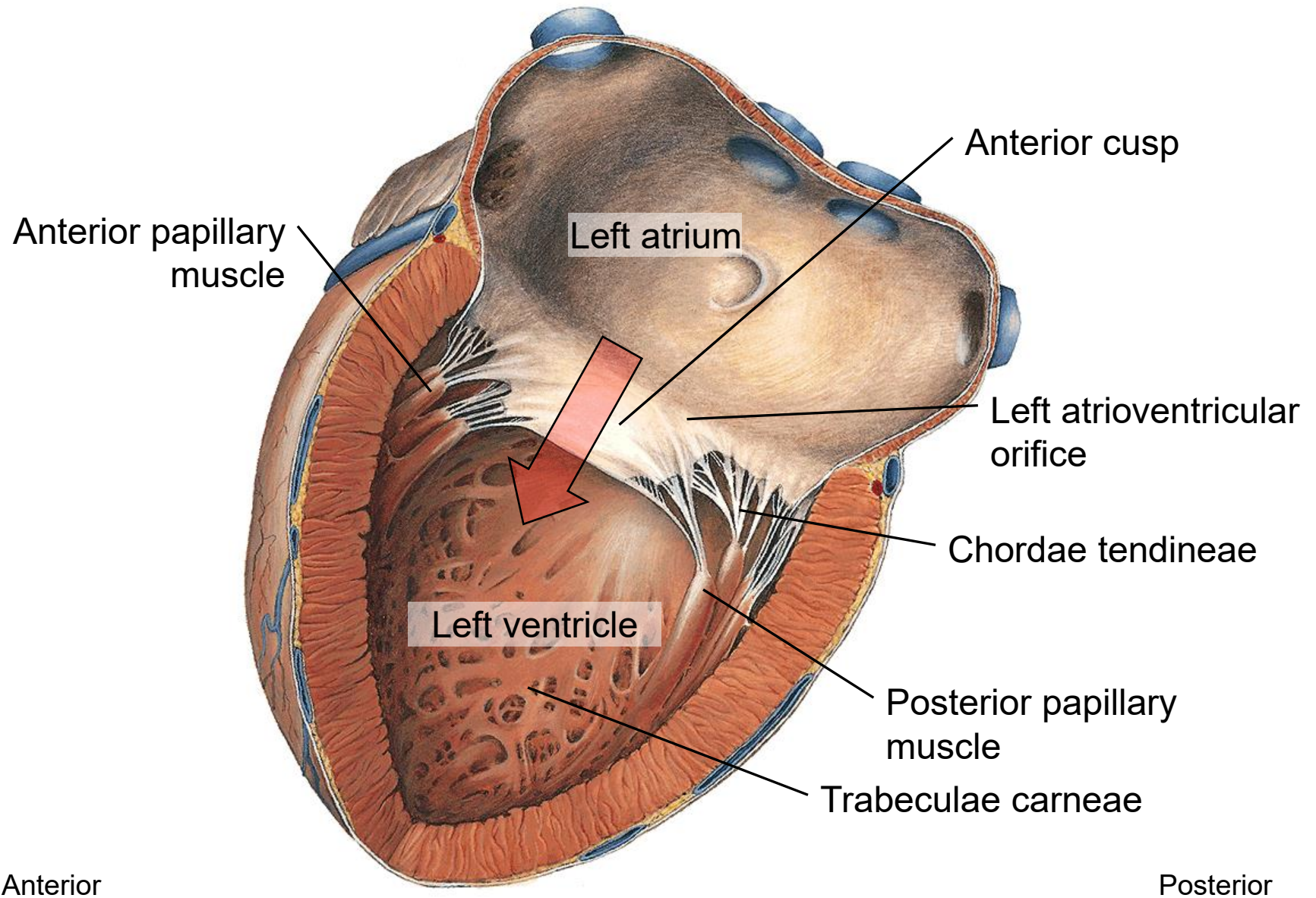

LEFT VENTRICLE

anterior view

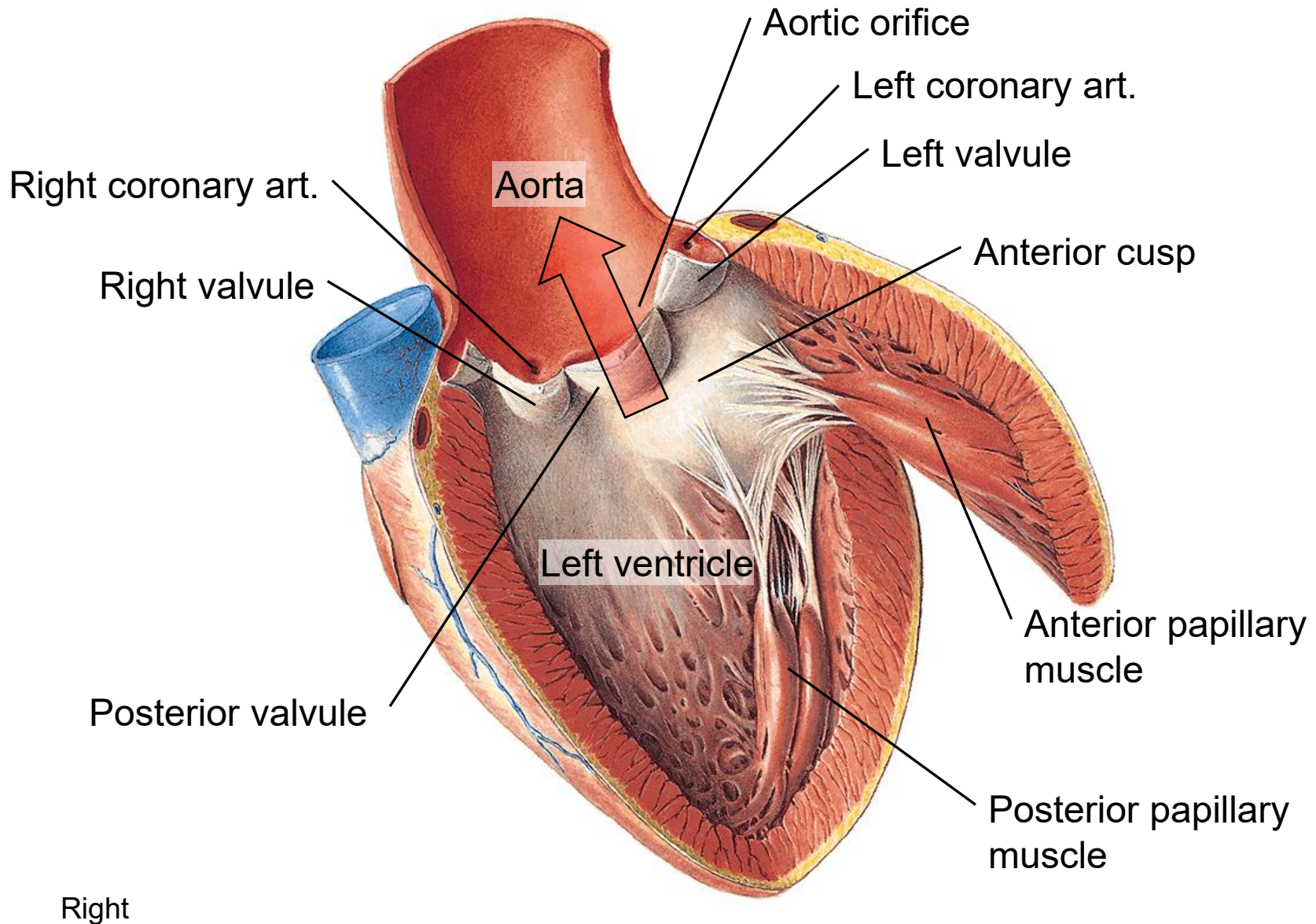

DIRECTION OF BLOOD FLOW



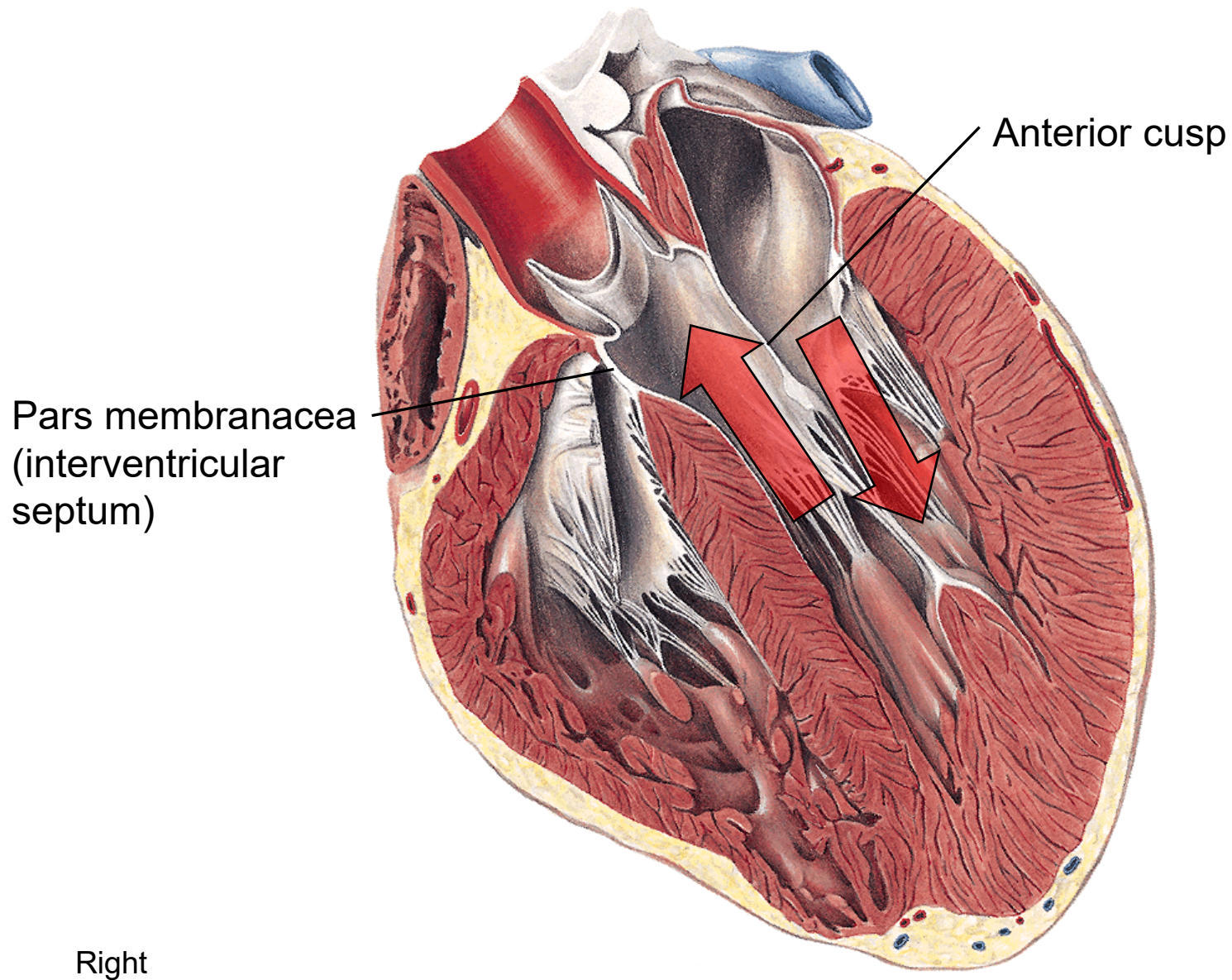

**LEFT VENTRICLE, LEFT ATRIUM,
MITRAL VALVE
view from left**





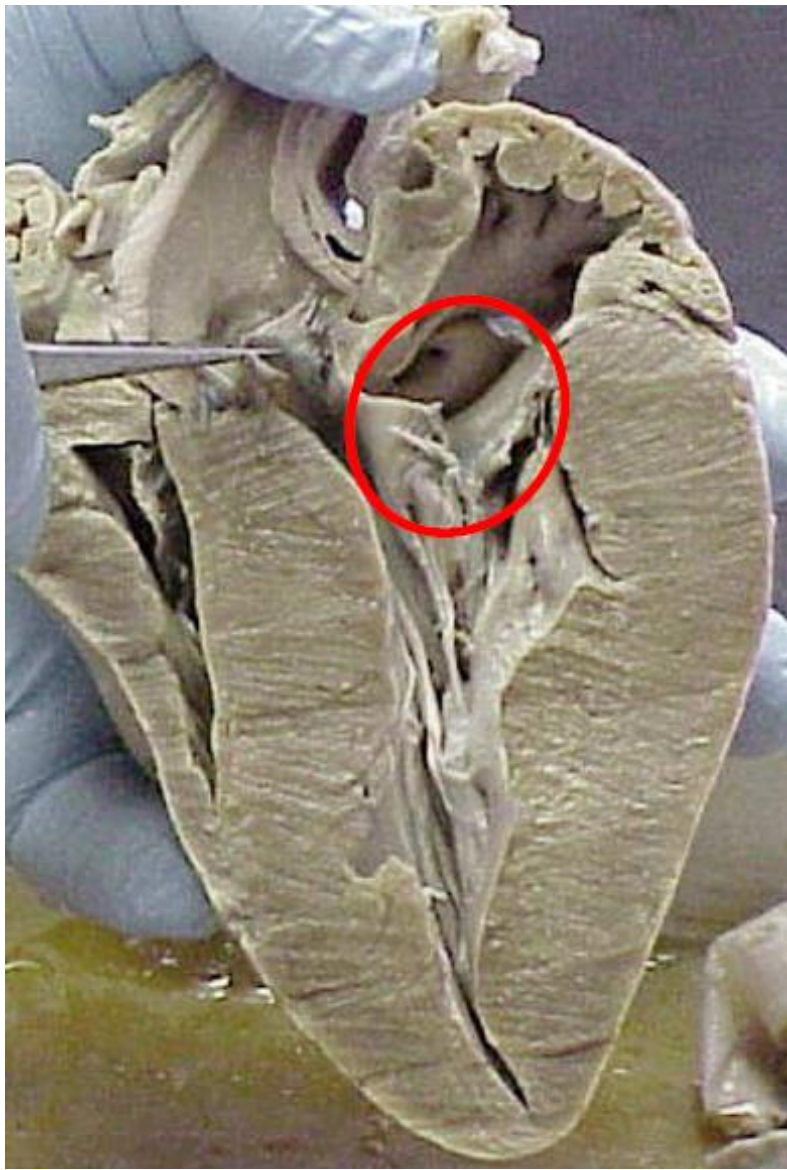

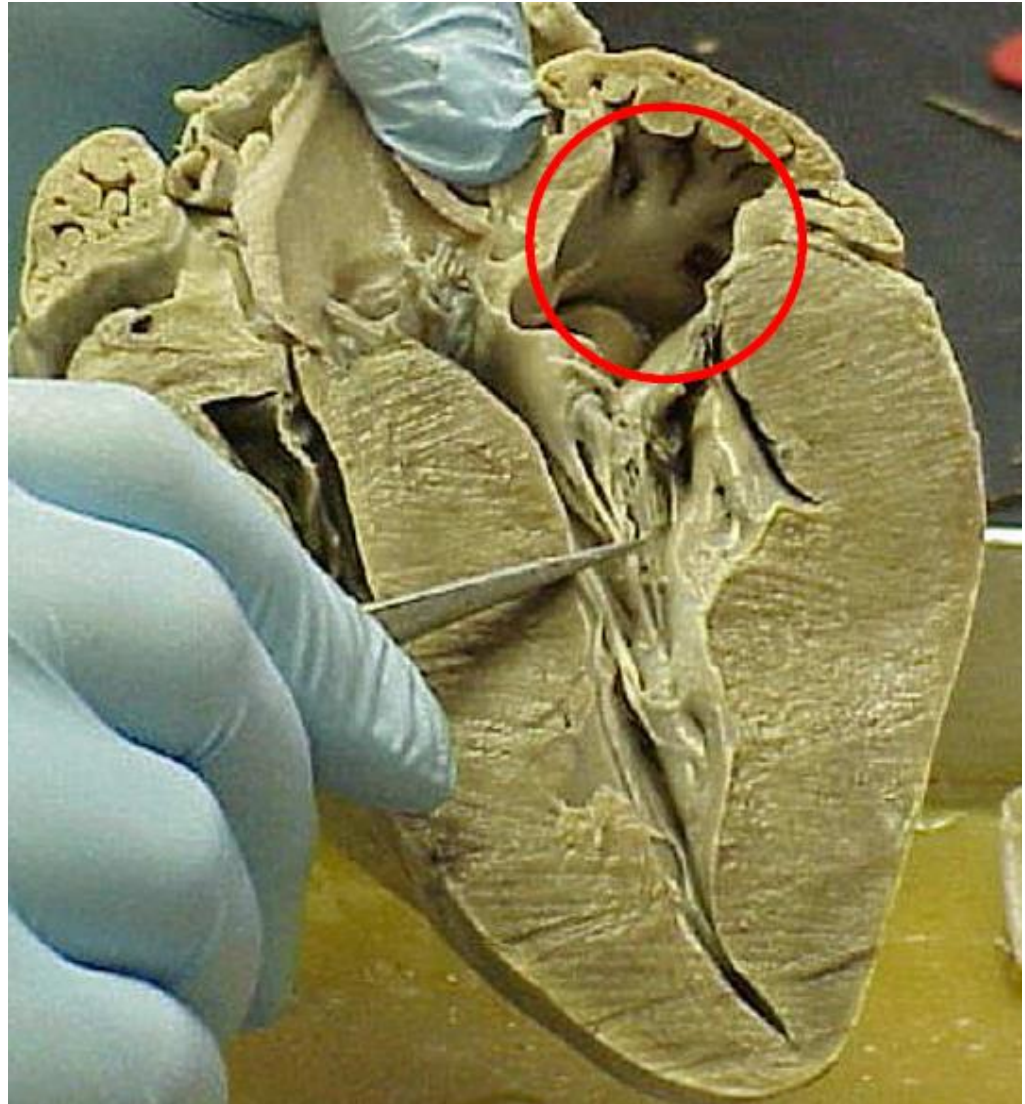

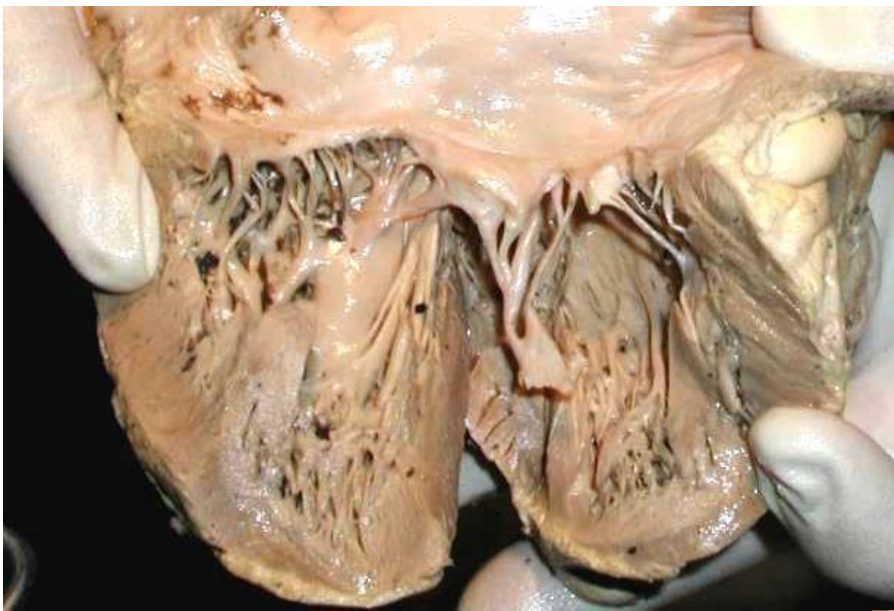

**LEFT VENTRICLE,
MITRAL VALVE
AORTA VALVE
view from left**

